Peertechz



JOURNAL OF

Cardiovascular Medicine and Cardiology

ISSN: 2455-2976

DOI: https://dx.doi.org/10.17352/jcn

Clinical Image

Giant calcified left coronary artery aneurysm

Samuël Jenard* and Badih El Nakadi

Department of cardio-thoracic surgery, CHU Marie Curie, Charleroi, Belgium

Received: 04 July, 2020 Accepted: 11 July, 2020 Published: 14 July, 2020

*Corresponding author: Samuël Jenard, Department of cardio-thoracic surgery, CHU Marie Curie, Charleroi, 77 rue Victor Allard, 1080 Uccle, Belgium, Tel: +32-499191051; E-mail: samuel.jenard@gmail.com

ORCID: https://orcid.org/0000-0002-8584-0863

Keywords: Aneurysm; Coronary artery; Radiography; Surgery

https://www.peertechz.com



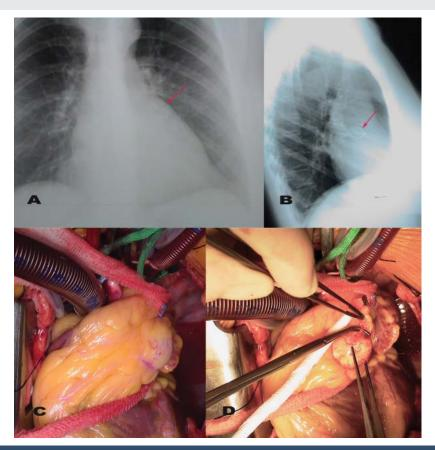

Figure 1: Preoperative chest X-rays of a 54-year-old woman admitted for stable angina showing a nodular opacity in the left para-hilar region (A and B). Laboratory only showed a hypercholesterolemia. An EKG was performed showing a sinus bradycardia associated with first-degree atrioventricular bloc (PR 212ms). A coronarography described a calcific spheroid lesion with a para-aortic left situation. An occlusion of the LAD and a stenosis of the OM1 in the ostia estimated at 80-85% were also reported. During the coronary artery bypass, we discovered a hard and white tumor affecting the proximal LAD (C). The dissection showed a calcified aneurysm of the LAD of 2x1.5x1.5 cm (D). Pathological examination revealed an atherosclerotic etiology with no sign of inflammatory disease.

Copyright: © 2020 Jenard S, et al. This is an open-access article distributed under the terms of the Creative Commons Attribution License, which permits unrestricted use, distribution, and reproduction in any medium, provided the original author and source are credited.

220